

Broomfield VascLab		
Hosp Number	Consultant MJR	Date exam 13-05-2019

LOWER LIMB COLOUR DUPLEX VENOUS ASSESSMENT

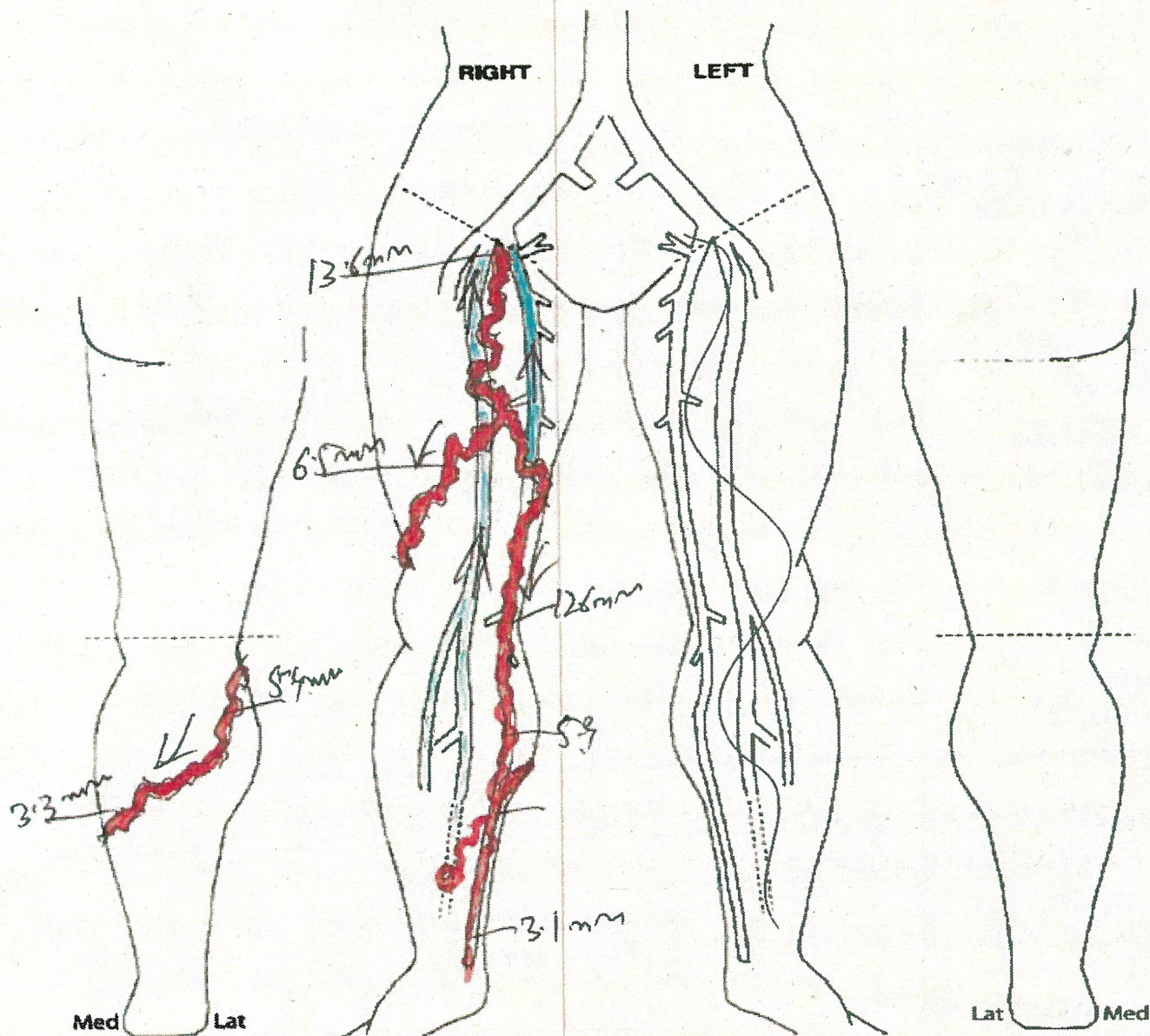

Right;

Anterior thigh vein incompetent, diameter 13.6 at junction , at mid thigh divided into medial and lateral branched. Medial joins LSV and it becomes incompetent and tortuous up to ankle (diameter 3.1mm to 12.6mm) .drain in a perforator 12cm above medial malleolus.

Lateral branch goes down to lateral knee ,swings around calf to join LSV at mid calf(diameter 3.3mm to 6.5mm).

LSV above mid thigh is patent and competent.

SSV and deep veins patent and competent.

Scan performed and reported by: Ikhlaz rana

[Signature]